The evidence is in...

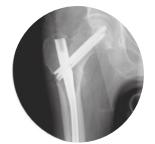

Smith&nephew TRIGEN° INTERTAN° Intertrochanteric Antegrade Nail

tisk of implant failure and reoperation

Faster time to fracture union

High return to pre-fracture status

How satisfied are you with current hip fracture outcomes?

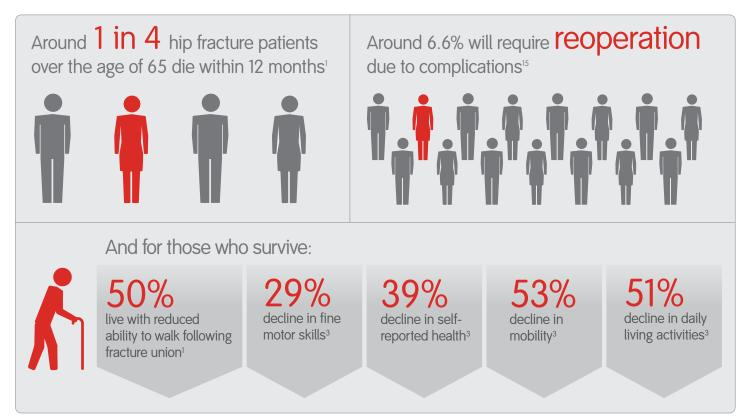

Your patients can enjoy life after a hip fracture

The evidence is in! Based on data from more than two-dozen published studies, the TRIGEN° INTERTAN° Intertrochanteric Antegrade Nail allows patients to experience:

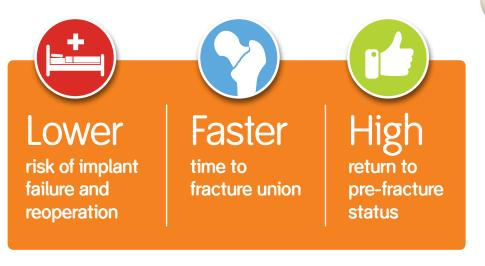

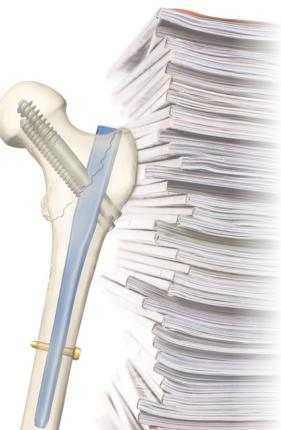

Here's how it works

THE REPORTED FOR



Maintain compression and eliminate Z-effect

Integrated screws thread together to generate push/pull forces that hold compression after instruments are removed and eliminate Z-effect



Control rotation during reduction

A worm gear mechanism converts rotation to active linear compression while stabilizing the medial fragment

Prevent periprosthetic fractures

A clothes pin distal tip is less rigid to decrease the stress riser and reduce the incidence of anterior thigh pain

Intertrochanteric rotational stability

The trapezoidal shape provides a pressfit in the metaphyseal region and positions more material on the lateral side of the nail where tensile/stretching forces tend to be greatest

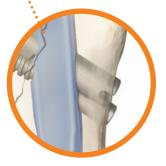

Eliminate medial migration

The head of the compression screw pushes medially against the nail and unloads stress forces off the lateral wall

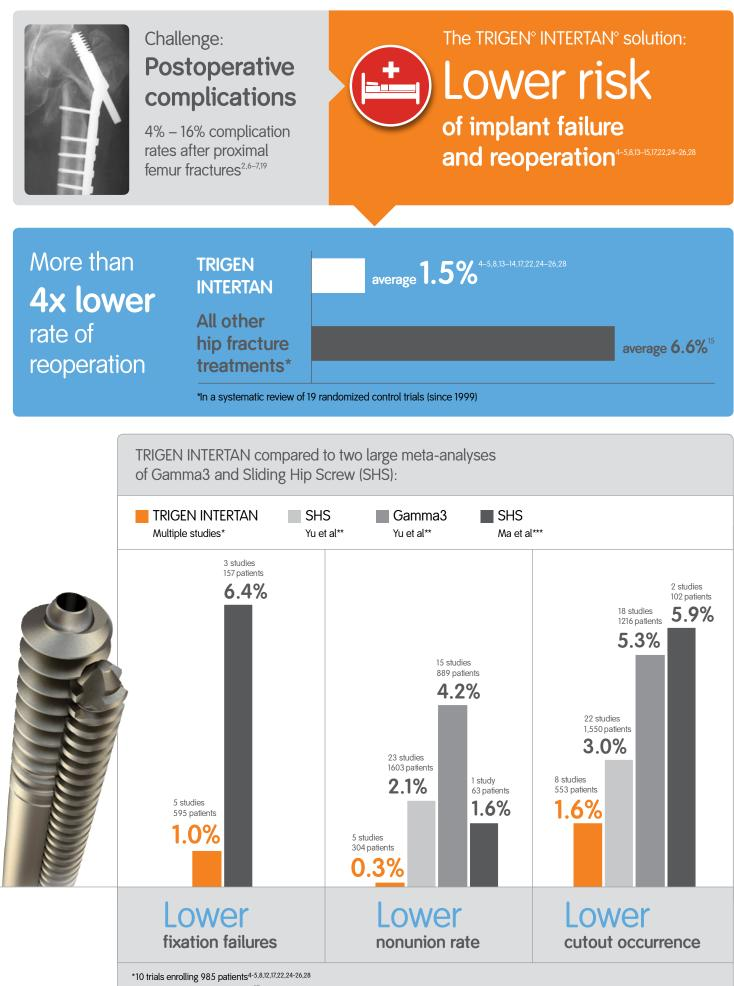

** 43 trials enrolling 6,911 patients²⁷

***14 trials enrolling 2,003 patients10



Lower risk of implant failure and reoperation

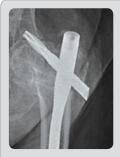

Challenge: Varus collapse

Varus collapse of the femoral head and neck

Lag screw cutout Revision surgery

The TRIGEN° INTERTAN° solution:

Significantly less varus collapse ⁵¹⁶²¹

84% less initial rotation and varus collapse⁶

In a biomechanical simulated gait study comparing TRIGEN INTERTAN and Gamma3

2.5x less

varus collapse when compared to the single screw device²¹

In a retrospective clinical study comparing TRIGEN INTERTAN and Gamma3

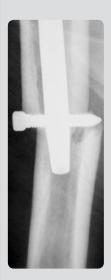

Challenge: Peri-implant fractures

Rigid distal tip

Secondary shaft fractures at the distal tip of the nail

Revision surgery

The TRIGEN INTERTAN solution:

LOW risk of secondary femoral fractures with the use of a short nail¹⁷²⁶

Effective

in reducing the potential role of the tip of the short nail as a stress riser²⁶

Quote taken from a single prospective comparative study

NO femoral shaft fractures¹⁷

In a single study with radiographic analysis of the TRIGEN INTERTAN nail at healing



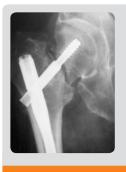

Challenge: Delayed healing and non-unions

Insufficient stabilization

Excessive micromotion of the fracture site Delayed healing and non-union

The TRIGEN° INTERTAN° solution:

Faster time to fracture union 58-9,172022-24,26,28



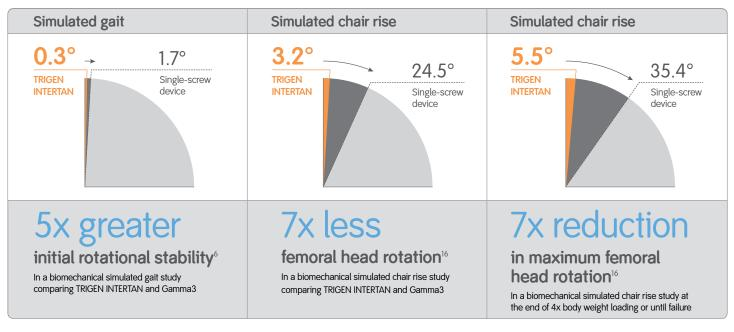

No non-unions

in radiographic analysis of the **TRIGEN INTERTAN** nail^{5,17,26}

In three clinical studies of the TRIGEN INTERTAN nail

Disclaimer: The results of in vitro simulation testing have not been proven to predict clinical performance.

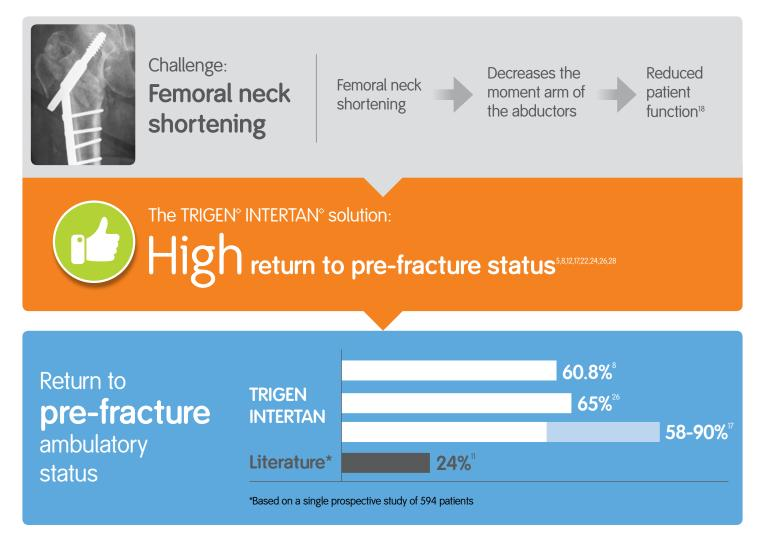



Statistically **significant improvement** in post-operative pain and mobility⁷

In a single prospective study of the TRIGEN INTERTAN

Low incidence of femoral neck shortening^{17,18,21-22}

2x less femoral neck shortening^a

In a retrospective, comparative clinical study of TRIGEN INTERTAN compared to Gamma3

Less screw backup, femoral shortening, and varus collapse²²

In a prospective, randomized clinical study of TRIGEN INTERTAN compared to PFNA

NO uncontrolled collapse of the neck¹⁷

In a single prospective study with radiographic analysis of the TRIGEN INTERTAN nail at healing

References:

1. American Academy of Orthopaedic Surgeons. Hip fractures in seniors: a call for health system reform. Position Statement 1144. Rosemont, IL: 1999.

2. Baumgaertner M, Solberg B. Awareness of tip-apex distance reduces failure of fixation of trochanteric fractures of the hip. J Bone Joint Surg Br. 1997;79:969–971;

3. Bentler SE, Liu L, Obrizan M, Cook EA, Wright KB, Geweke JF, et al. The aftermath of hip fracture: discharge placement, functional status change, and mortality. Am. J Epidemiol. 2009 Nov 15;170(10): 1290-9. doi: 10.1093/aje/kwp266.

4. Erez O, Dougherty PJ. Early complications associated with cephalomedullary nail for intertrochanteric hip fractures. The journal of trauma and acute care surgery. Feb 2012;72(2):E101-105.

5. Galli M, Ciriello V, Bocchino L, Gangemi NM, Peruzzi M, Marzetti E. Clinical and functional outcomes of internal fixation with intertrochanteric antegrade nail in older patients with proximal extracapsular femoral fractures. Eur J Trauma Emerg Surg. 2013/10/17 2013:1-6.

6. Hoffmann S, Paetzold R, Stephan D, Püschel K, Buehren V, Augat P. Biomechanical evaluation of interlocking lag screw design in intramedullary nailing of unstable pertrochanteric fractures. J Orthop Trauma. 2013;27(9):483-490.

7. Hsueh KK, Fang CK, Chen CM, et al. Risk factors in cutout of sliding hip screw in intertrochanteric fractures: an evaluation of 937 patients. Int Orthop. 2010;34:1273–1276;

8. Kim JW, Kim TY, Ha YC, Lee YK, Koo KH. Outcome of intertrochanteric fractures treated by intramedullary nail with two integrated lag screws: A study in Asian population. Indian J Orthop. Jul-Aug 2015;49(4):436-441.

9. Liu Y, Tao R, Liu F, Wang Y, Zhou Z, Cao Y, et al. Mid-term outcomes after intramedullary fixation of peritrochanteric femoral fractures using the new proximal femoral nail antirotation (PFNA). Injury 2010;41:810–7. http:// dx.doi.org/10.1016/j.injury.2010.03.020.

10. Ma KL et al. Proximal femoral nails antirotation, Gamma nails, and dynamic hip screws for fixation of intertrochanteric fractures of femur: A Meta-Analysis. 2014. Orthopaedics & traumatology: Surgery and Research 100, 859-866.

11. Magaziner J, Fredman L, Hawkes W, Hebel JR, Zimmerman S, Orwig DL, Wehren L. Changes in functional status attributable to hip fracture: a comparison of hip fracture patients to communitydwelling aged. Am J Epidemiol. 2003; 157:1023-31.

12. Matre K, Vinje T, Havelin LI, et al. TRIGEN INTERTAN intramedullary nail versus sliding hip screw: a prospective, randomized multicenter study on pain, function, and complications in 684 patients with an intertrochanteric or subtrochanteric fracture and one year of follow-up. The Journal of bone and joint surgery. American volume. Feb 6 2013;95(3):200-208.

13. Mir HR, Edwards P, Sanders R, Haidukewych G. latrogenic displacement of minimally or nondisplaced intertrochanteric fractures during intramedullary fixation: incidence, potential etiologies, and clinical impact. Current Orthopaedic Practice. 2013;24(1):58-63.

14. Mir HR, Edwards P, Sanders R, Haidukewych G. Results of cephallomedullary nail fixation for displaced intracapsular femoral neck fractures. Journal of orthopaedic trauma. 2011;25(12):714-720.

15. Mundi S et al. Similar mortality rates in hip fracture patients over the past 31 years: A systematic review of RCTs. Acta Orthopaedica 2014; 85(1): 54-59.

16. Nayak A, Smithson I, Cooper S, Cox J, Marberry, S, Santoni BG, et al. Comparison of femoral head rotation and varus collapse between a single and integrated dual screw intertrochanteric hip fracture fixation device using a chair rise biomechanical model. Abstract presented at: Orthopaedic Trauma Association Annual Meeting; October 15-18, 2014; Tampa, FL, USA.

17. Ruecker AH, Rupprecht M, Gruber M, Gebauer M, Barvencik F, Briem D, et al. The treatment of intertrochanteric fractures: results using an intramedullary nail with integrated cephalocervical screws and linear compression. J Orthop Trauma 2009;23:22–30.

18. Rueger J, Moore C. Shortening of the femoral neck following peritrochanteric fracture. Bone Joint Sci. 2011 May;2(5).

19. Rupprecht M, Grossterlinden L, Ruecker AH, et al. A comparative biomechanical analysis of fixation devices for unstable femoral neck fractures: the Intertan versus cannulated screws or a dynamic hip screw. J Trauma. 2011;71:625–634

20. Sahin EK, Imerci A, Kınık H, Karapınar L, Canbek U, Savran A. Comparison of proximal femoral nail antirotation (PFNA) with AO dynamic condylar screws (DCS) for the treatment for unstable peritrochanteric femoral fractures. Eur J Orthop Surg Traumatol 2014;24:347–52.

21. Serrano-Riera R, Blair JA, Downes K, Sanders R. Cephalo-medullary nail fixation of intertrochanteric fractures: are two proximal screws better than one? Abstract presented at: Orthopaedic Trauma Association Annual Meeting; October 15-18, 2014; Tampa, FL, USA.

22. Seyhan M, Turkmen I, Unay K, Ozkut AT. Do PFNA devices and Intertan nails both have the same effects in the treatment of trochanteric fractures? A prospective clinical study. J Orthop Sci. Nov 2015;20(6):1053-1061.

23. Tao R, Lu Y, Xu H, Zhou ZY, Wang YH, Liu F. Internal fixation of intertrochanteric hip fractures: a clinical comparison of two implant designs. Sci World J 2013;2013:1–8.

24. Wang Q, Yang X, He HZ, Dong LJ, Huang DG. Comparative study of InterTAN and Dynamic Hip Screw in treatment of femoral intertrochanteric injury and wound. International journal of clinical and experimental medicine. 2014;7(12):5578-5582.

25. Wu D, Ren G, Peng C, Zheng X, Mao F, Zhang Y. InterTan nail versus Gamma3 nail for intramedullary nailing of unstable trochanteric fractures. Diagnostic pathology. 2014;9:191

26. Wu Y, Watson JT, Kuldjanov D, Jackman J. Rotationally stable fixation for intertrochanteric hip fractures: the Intertan experience, surgical technique, and outcomes. Techniques in Ortho. 2014; 29;3:120–132

27. Yu J et al. Internal fixation treatments for intertrochanteric fracture: a systematic review and meta-analysis of randomized evidence. Nature Scientific Reports. 2015.

28. Zhang S, Zhang K, Jia Y, Yu B, Feng W. InterTan nail versus Proximal Femoral Nail Antirotation-Asia in the treatment of unstable trochanteric fractures. Orthopedics. Mar 2013;36(3):e288-294.

Supporting healthcare professionals for over 150 years

Smith & Nephew, Inc. 1450 Brooks Road Memphis, TN 38116

USA

www.smith-nephew.com

Telephone: 1-901-396-2121 Information: 1-800-821-5700 Orders/Inquiries: 1-800-238-7538

^oTrademark of Smith & Nephew.